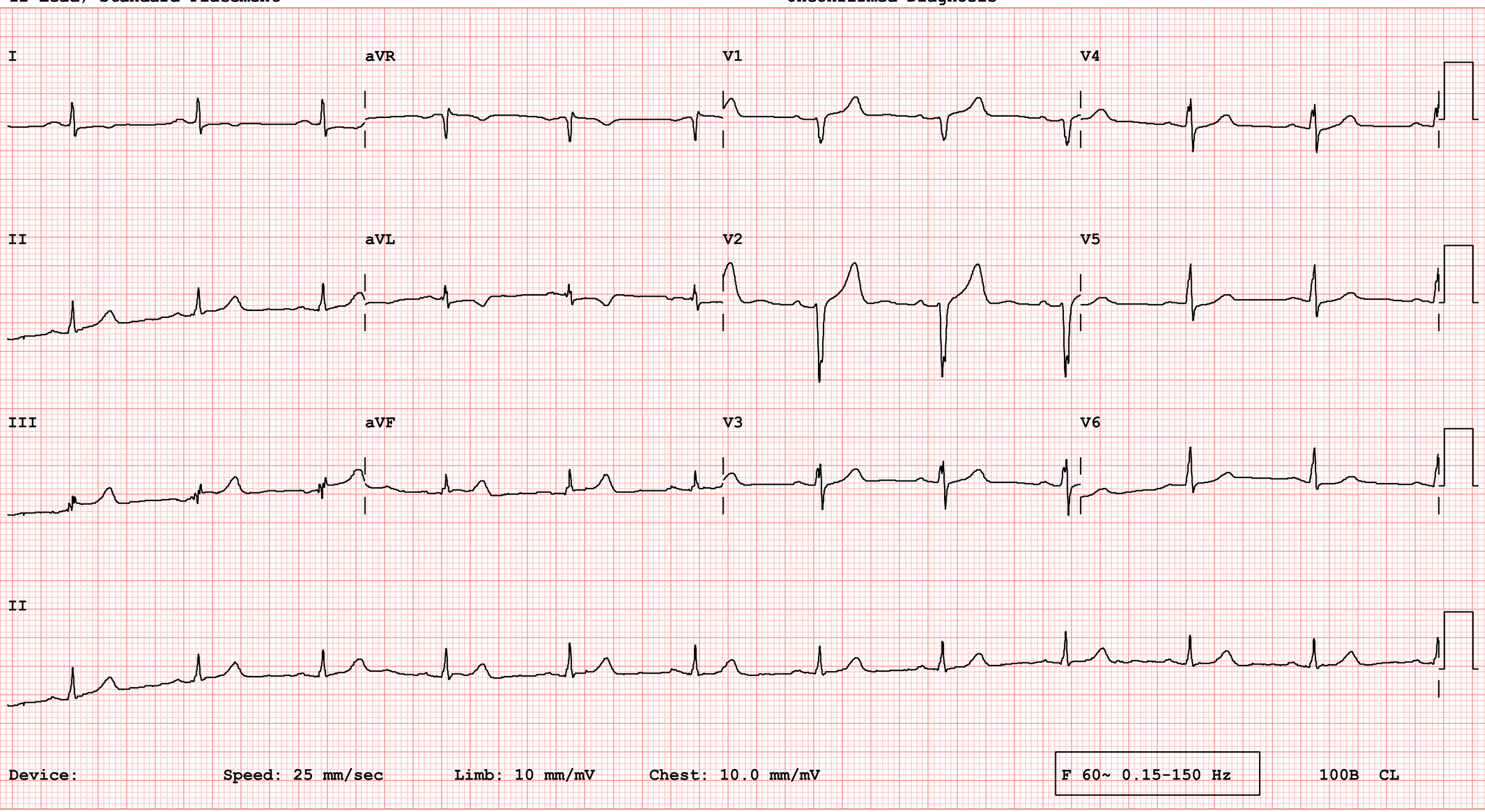
SAI VENKATESHWARLU 11/05/2024 10:14:12

63 Years Male SRINIVASA HEART CENTRE,HNK,WGL.

Rate	69	. SINUS RHYTHM.....normal P axis, V-rate 50- 99
RR	870	. BORDERLINE LOW VOLTAGE, EXTREMITY LEADS.....all extremity leads <0.6mV
PR	158	. NONSPECIFIC T ABNORMALITIES, LATERAL LEADS.....T <-0.10mV, I aVL V5 V6
QRSD	94	. BORDERLINE ST ELEVATION, ANTERIOR LEADS.....ST >0.15mV in V1-V4
QT	375	. BASELINE WANDER IN LEAD(S) II,III,aVF,V1,V2
QTcB	402	
QTcF	393	
--AXIS--		
P	42	
QRS	55	
T	95	

- ABNORMAL ECG -

12 Lead; Standard Placement Unconfirmed Diagnosis



Device: Speed: 25 mm/sec Limb: 10 mm/mV Chest: 10.0 mm/mV F 60~ 0.15-150 Hz 100B CL P?